

Pelvic Girdle

ilium
ischium
pubis

PAGE #35&36



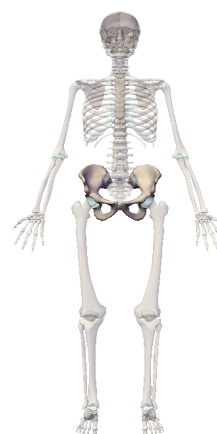

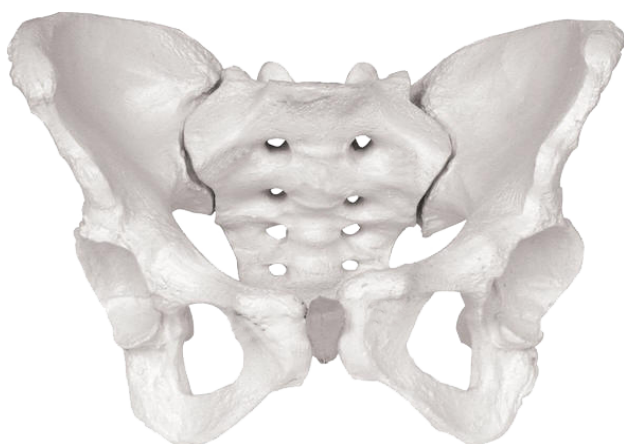

and features...

- **iliac crest**
- **acetabulum**
- **ischial tuberosity**
- **obturator foramen**
- **greater sciatic notch**
- **lesser sciatic notch**
- **auricular surface (sacroiliac joint)**
- **symphysis pubis (interpubic disc)**



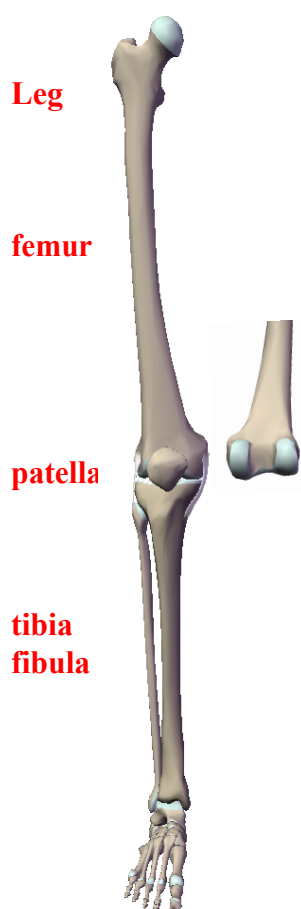

and features...

femur

- greater trochanter
- lesser trochanter
- head
- neck
- shaft
- medial epicondyle
- lateral epicondyle
- medial condyle
- lateral condyle
- intercondylar fossa

tibia

- medial epicondyle
- lateral epicondyle
- tibial tuberosity
- medial malleolus

fibula

- lateral malleolus



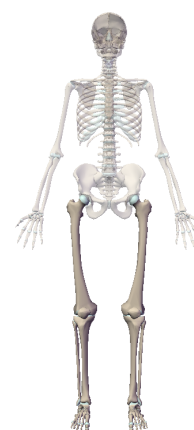

PAGE #38

Attachments

ANATOMY - Skull Bones.mp4